

FIGURE 1

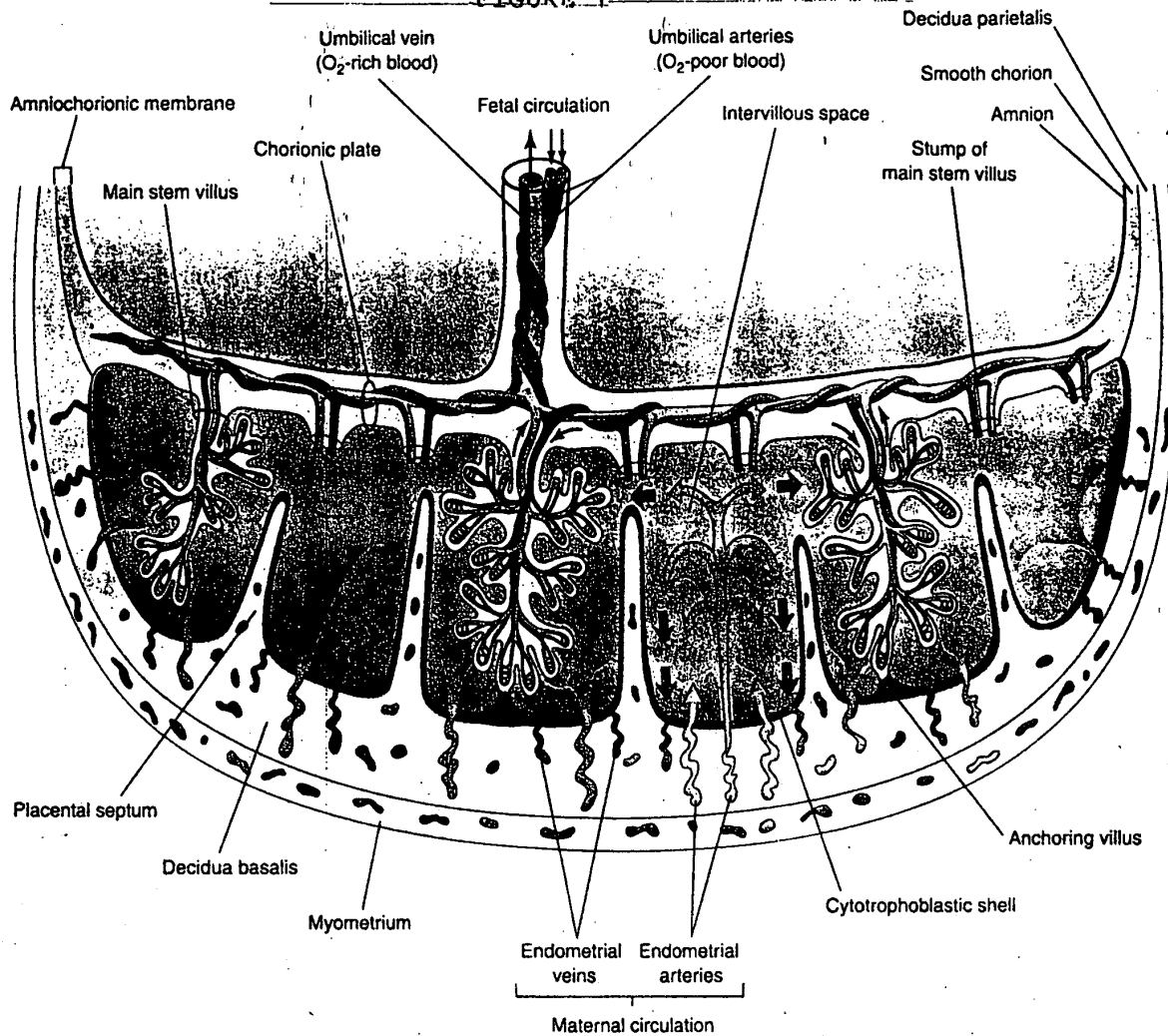

Figure 1. Transverse section of full-term placenta showing position of the amnion.

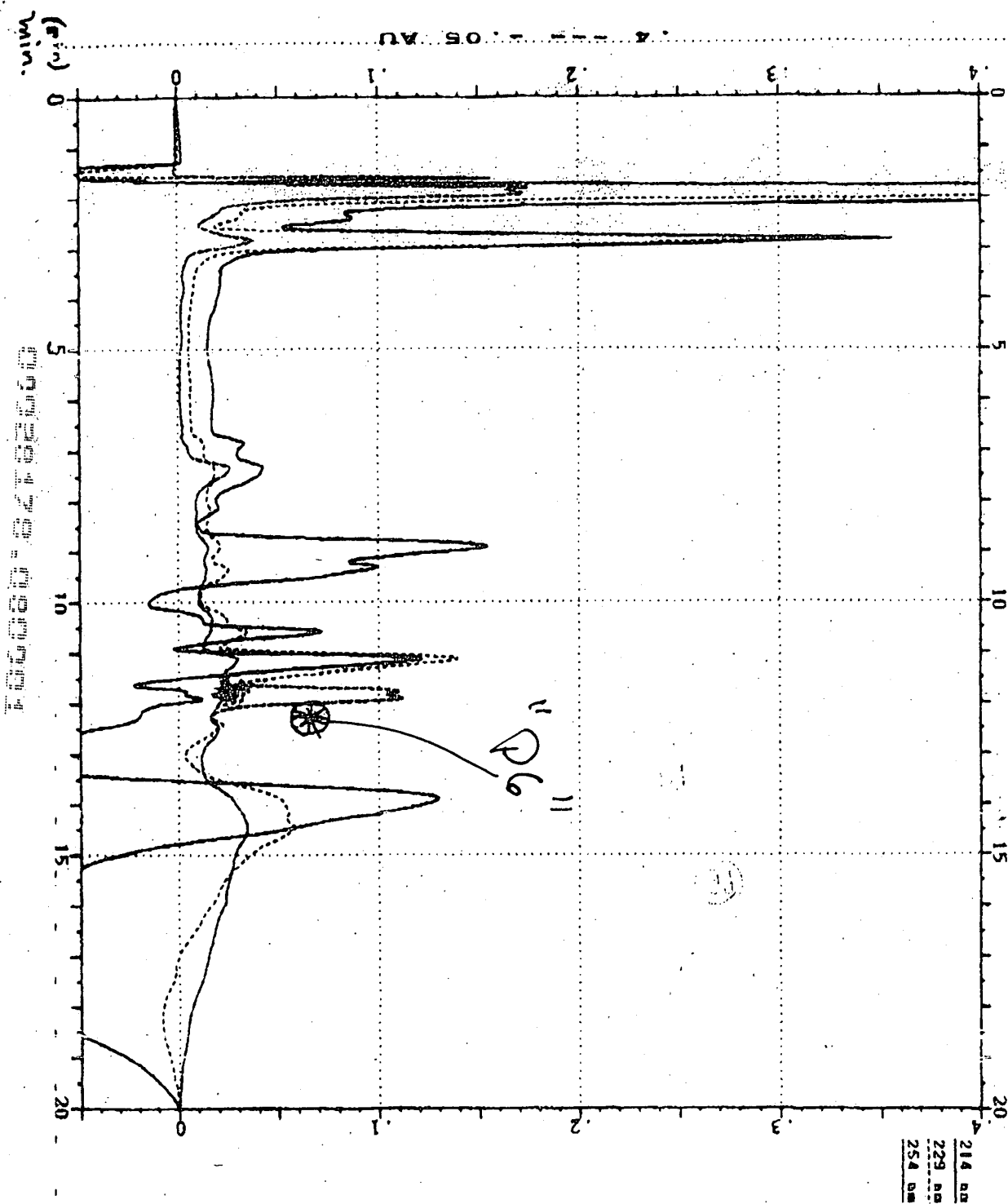

FIGURE 3

